



6yo MC DSH, Acutely down in hind end



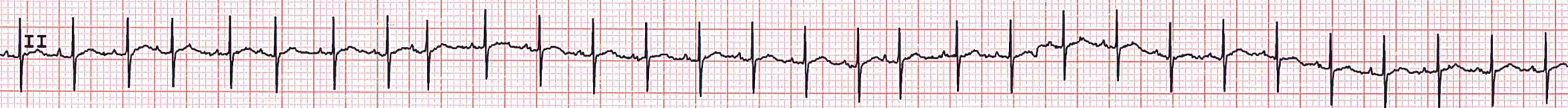

Speed: 25 mm/sec

Limb: 10 mm/mV

Chest: 10 mm/mV

60~ 0.15-150 Hz

P?

QT 320
QTc 574

--AXIS--

P Ind.

QRS -64

T



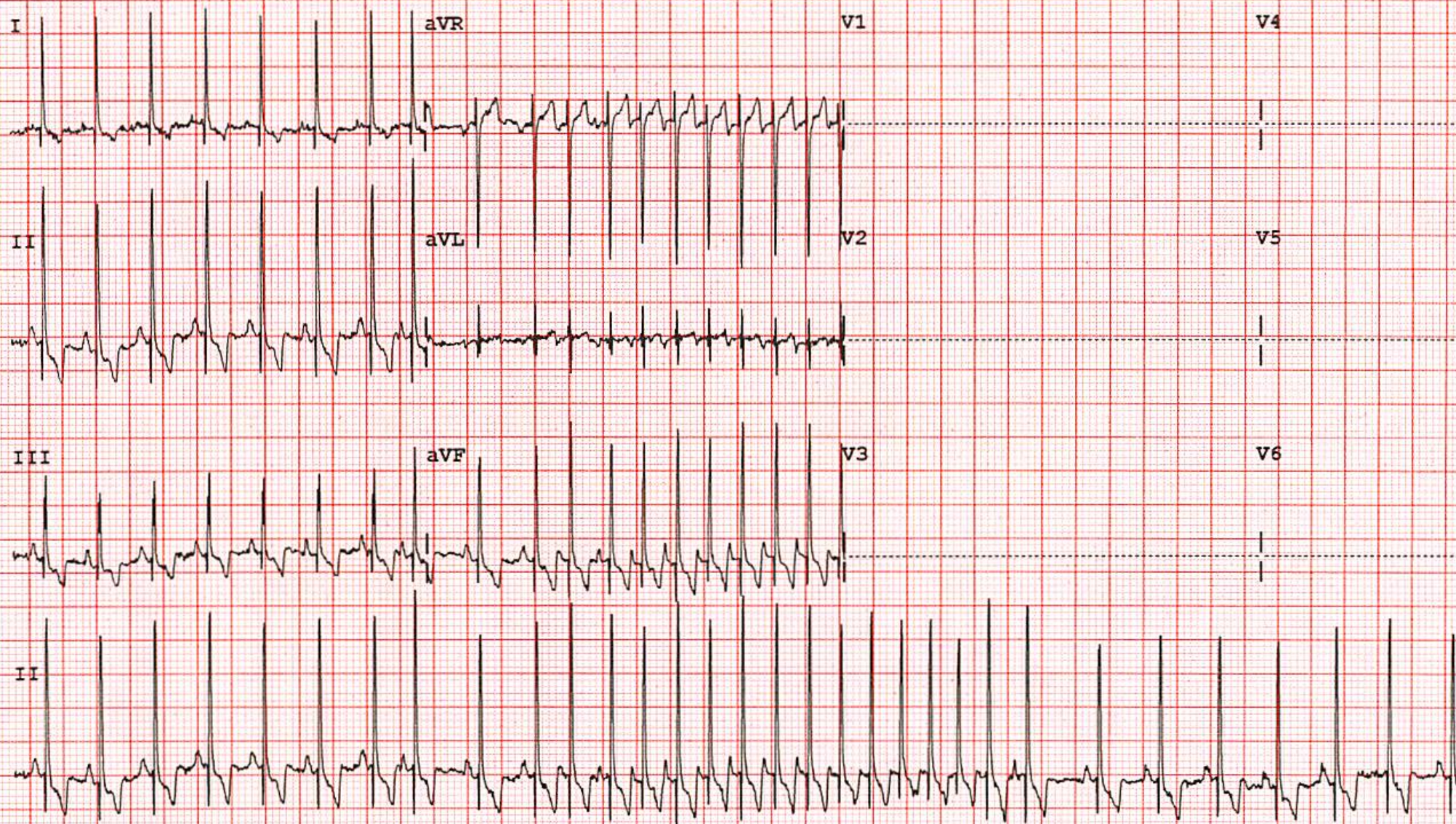

Dev: Speed: 25 mm/sec Limb: 10 mm/mV Chest: 10 mm/mV Electrode Off 60~ 0.15-150 Hz



Bubba

6yo MC Bulldog

Slowing down x 3m

Abdominal distension x 1wk



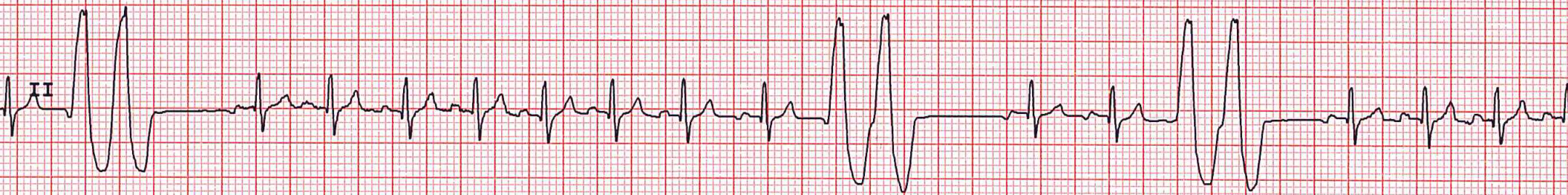

HR 140-150 on PE. Irregular rhythm.
Grade 3 late systolic murmur loudest at right apex



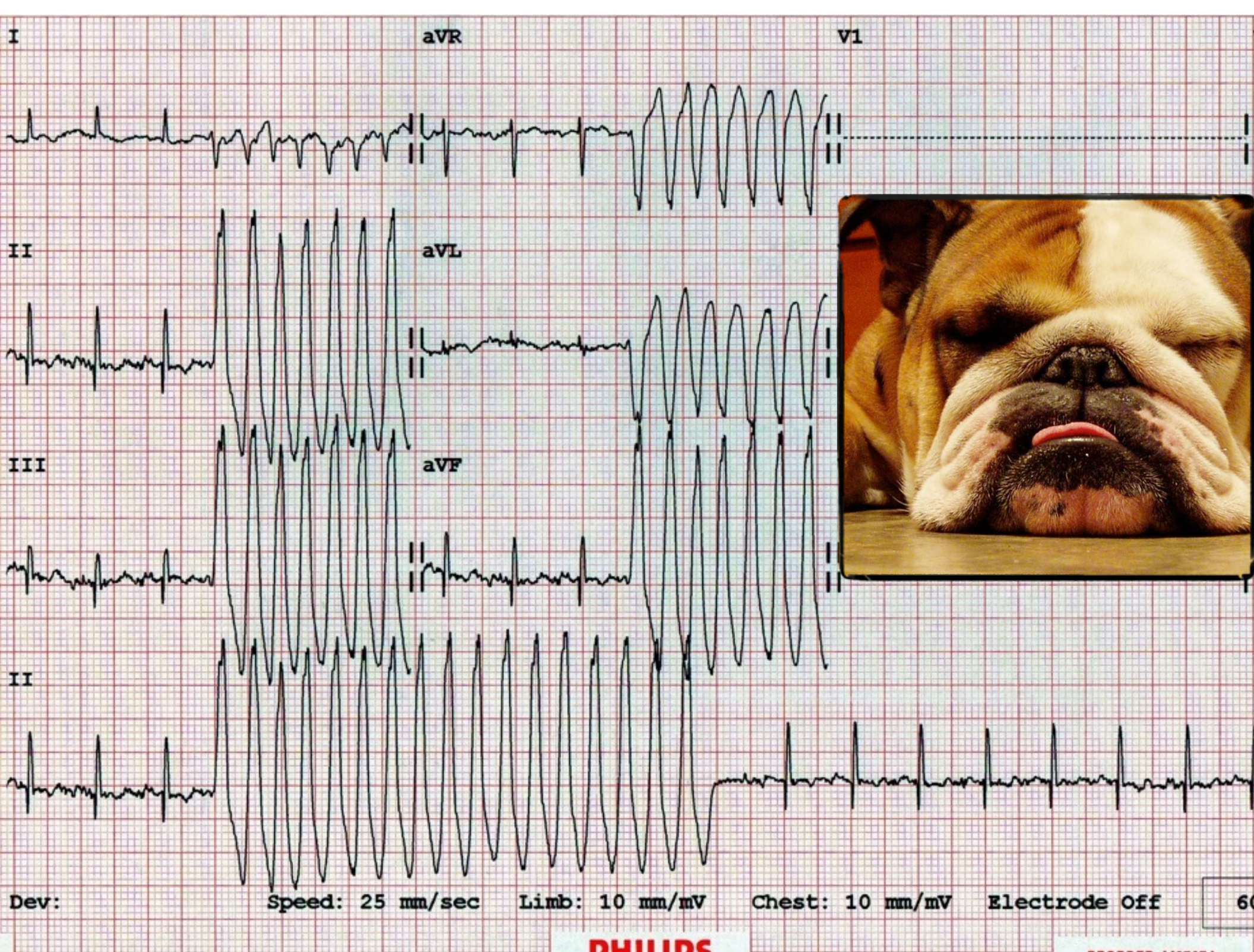

Rate 78
PR 176
QRSD 60
QT 268
QTc 305

--AXIS--

P Ind.
QRS 75
T 228

12yo FS Westie

Possibly slowing down over last year

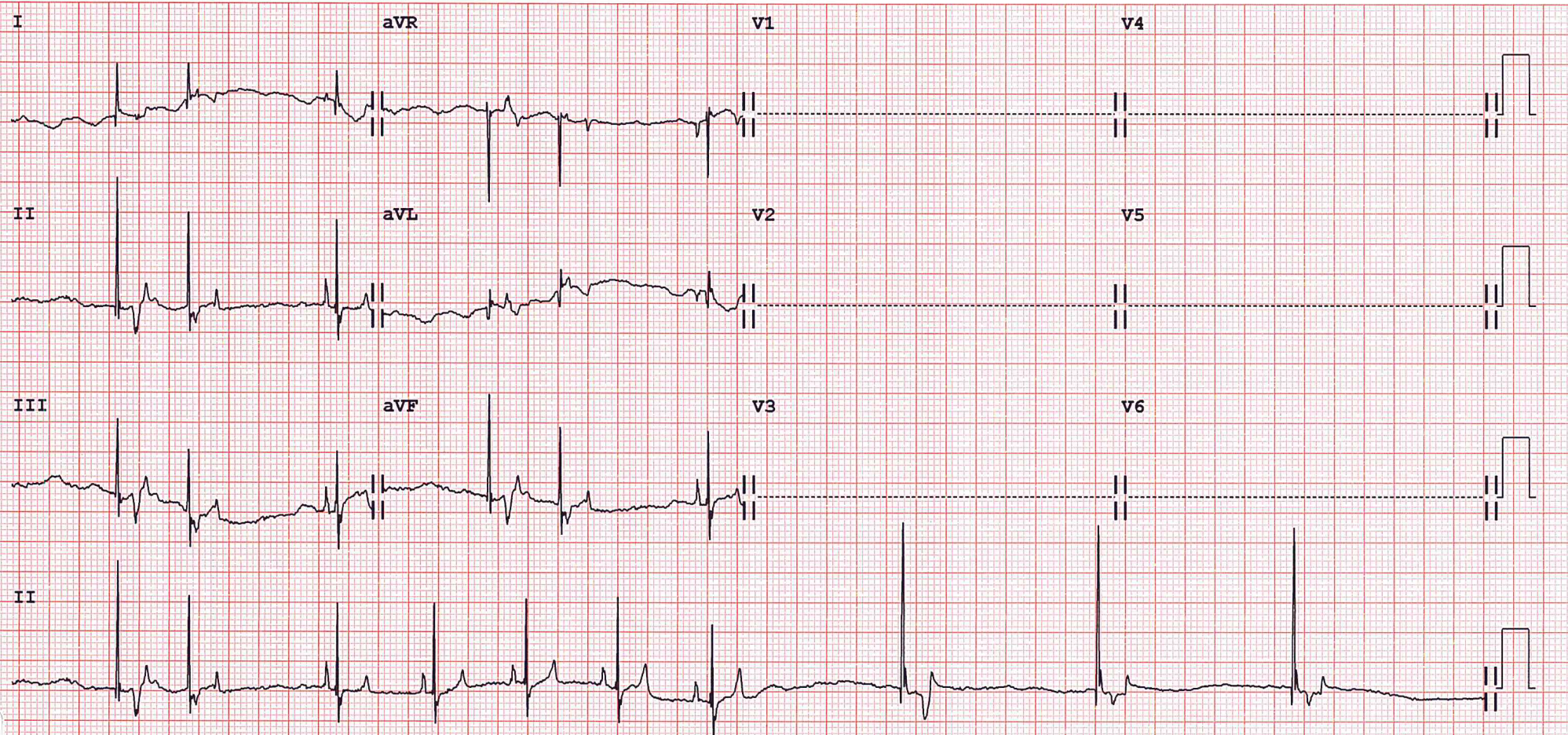

Dev: Speed: 25 mm/sec Limb: 10 mm/mV Chest: 10 mm/mV Electrode Off

60~ 0.15-150 Hz

PH08

P?



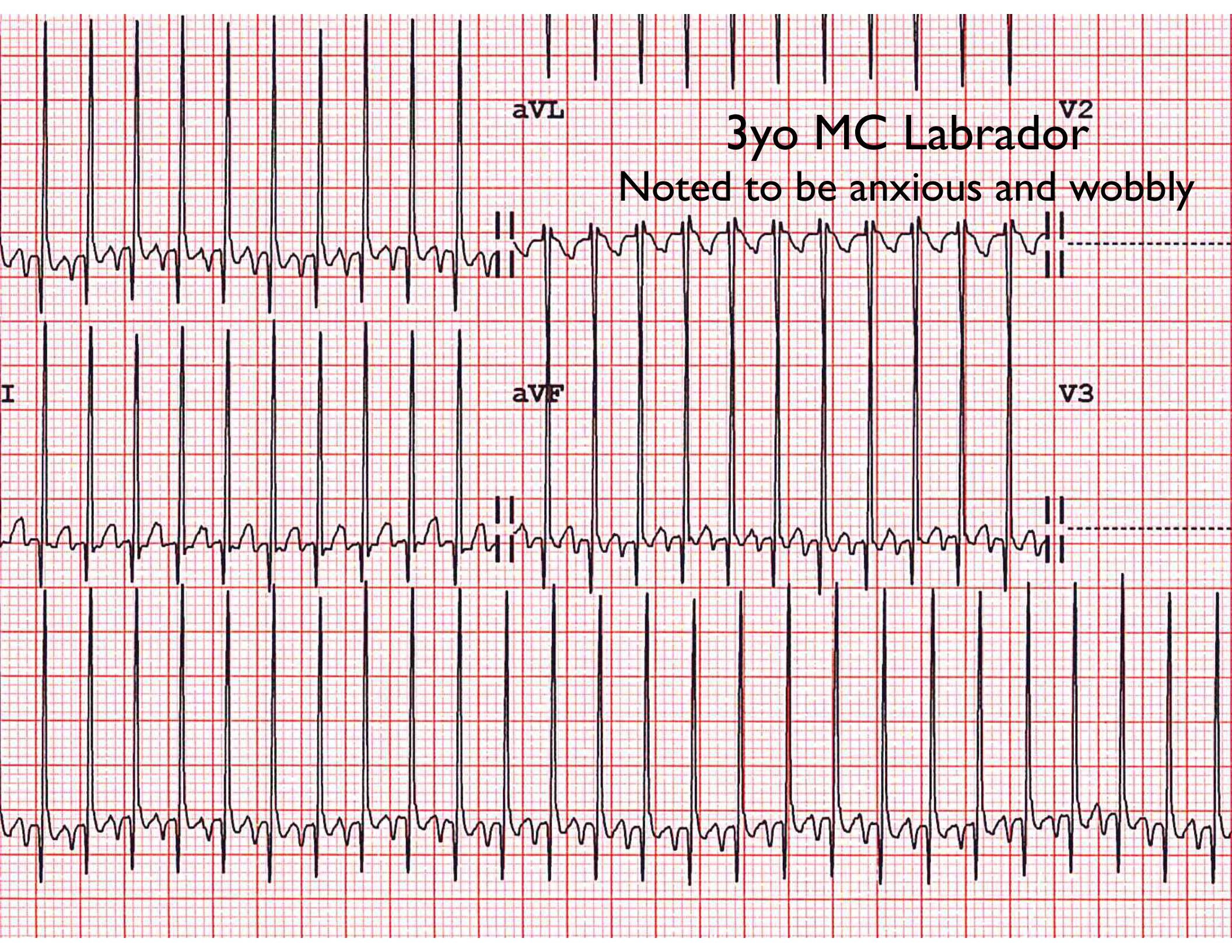

aVL

3yo MC Labrador

V2

Noted to be anxious and wobbly

I

aVF

V3

8yo FS Boxer - 30s Episode of Collapse on morning walk



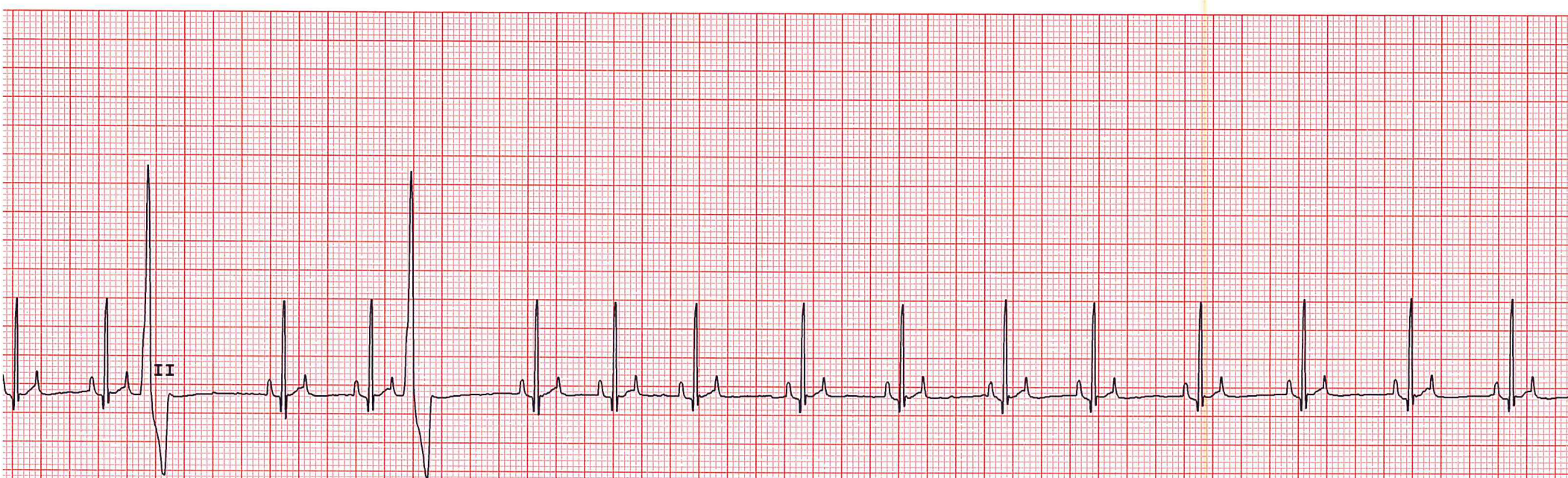

RSA with single monomorphic VPCs? Thoughts? Next step?

Rate 215
PR 108
QRSD 70
QT 180
QTc 340

--AXIS--
P Ind.
QRS 89
T -65

9yo MC Labrador-ish Mix

Slowing down over last 2 months - esp in last 2 weeks
Increased respiratory effort over last 24h

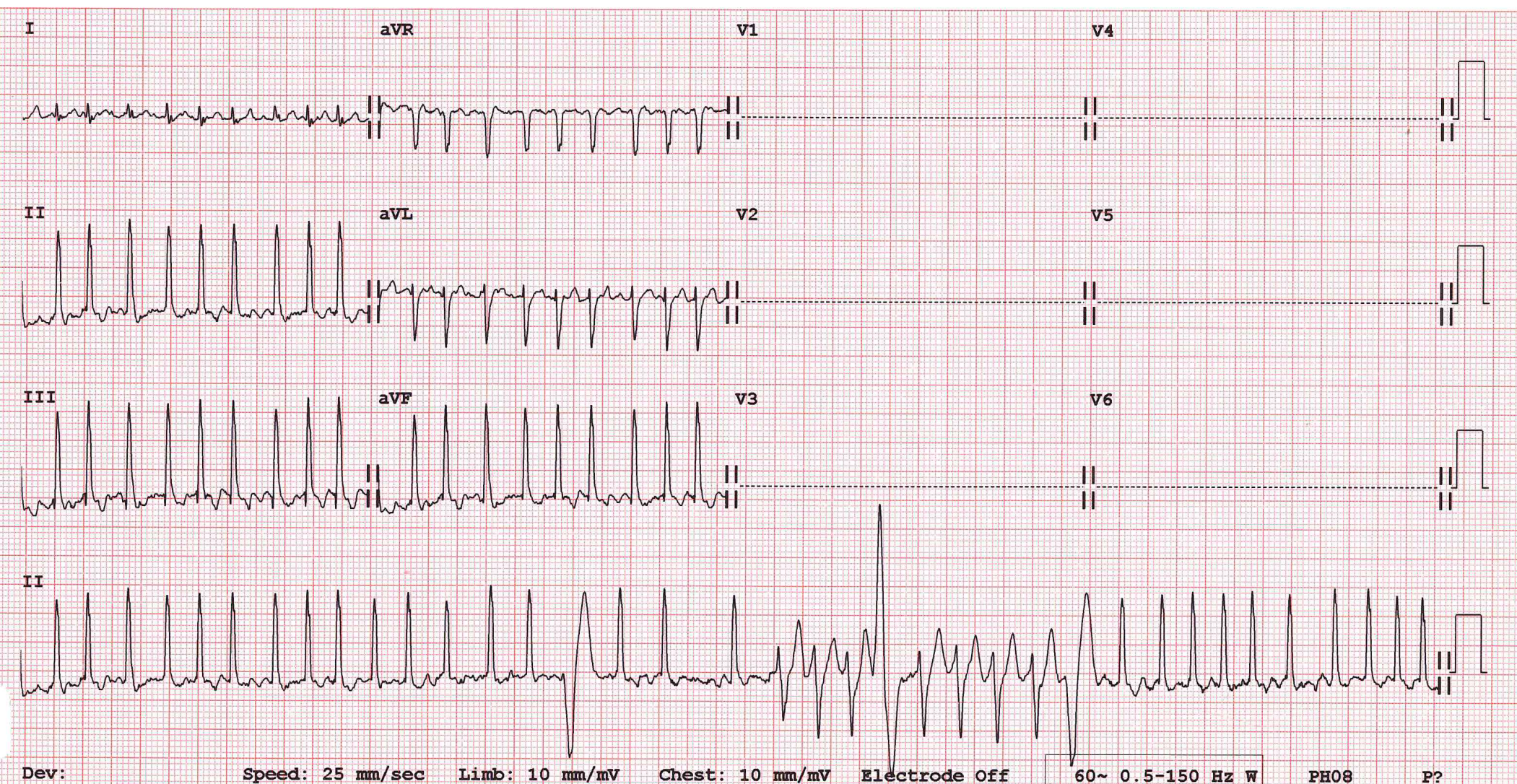

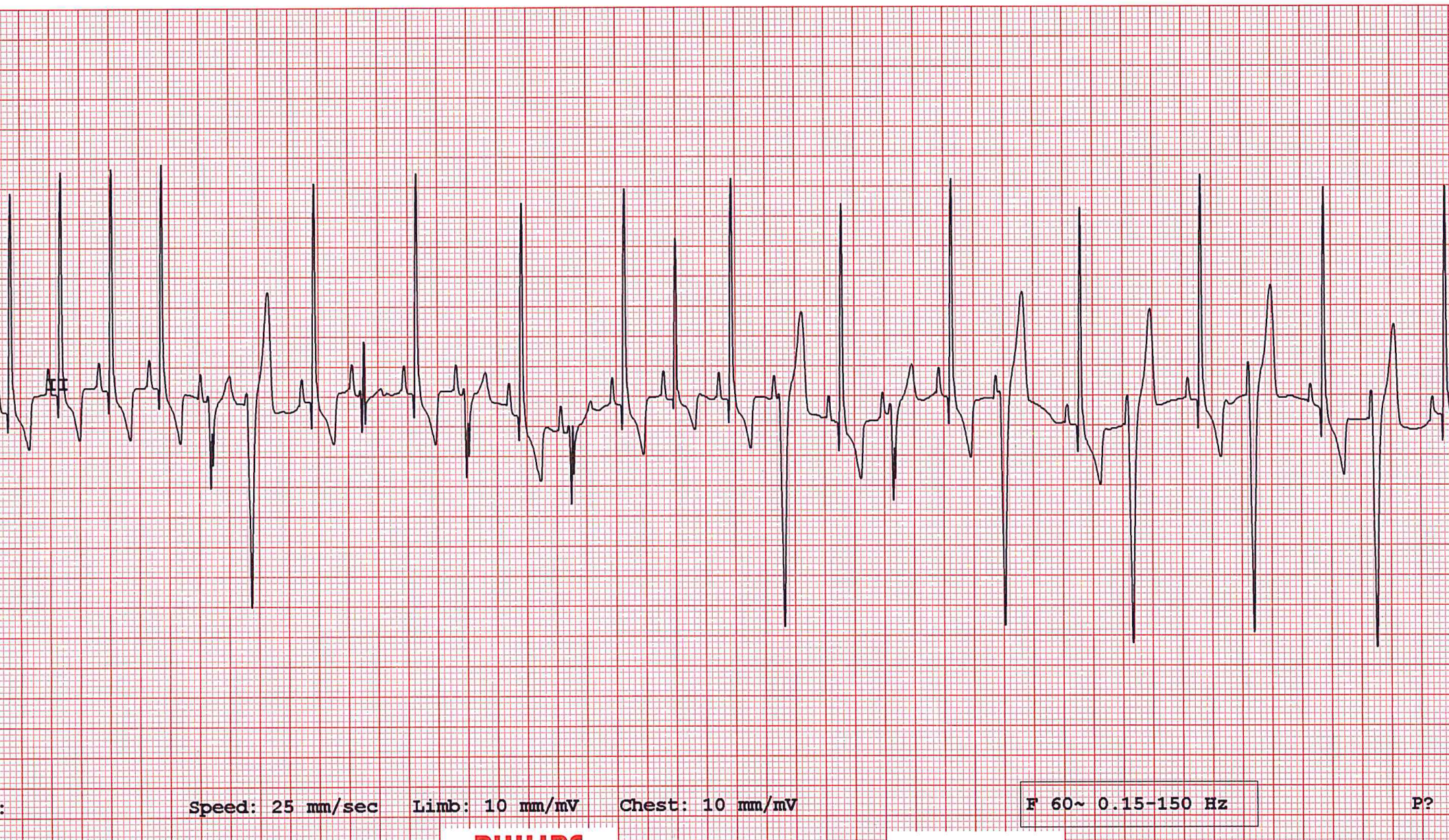

4yo MC Lab - Exercise intolerance & arrhythmia

14 yo MC Fel





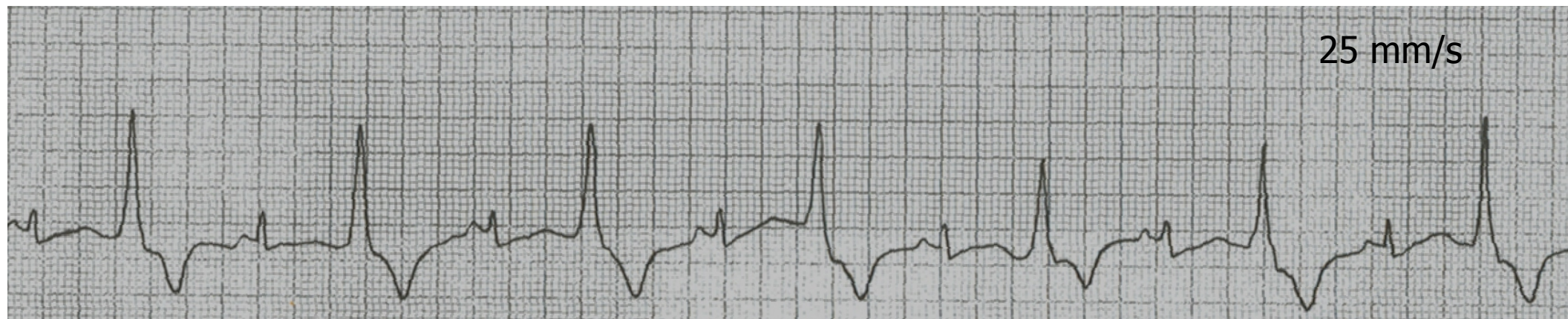

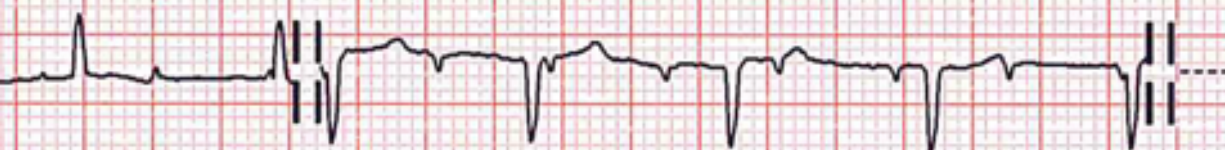

aVL

v2



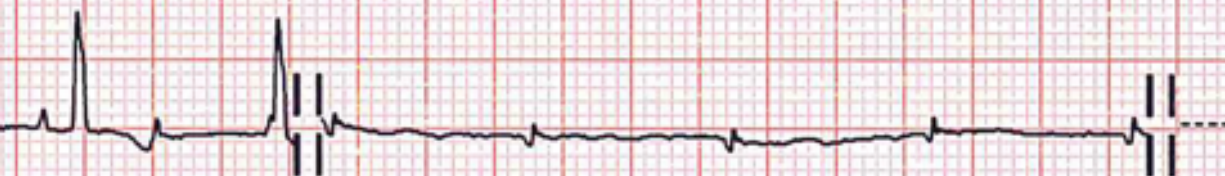

aVF

v3

v6



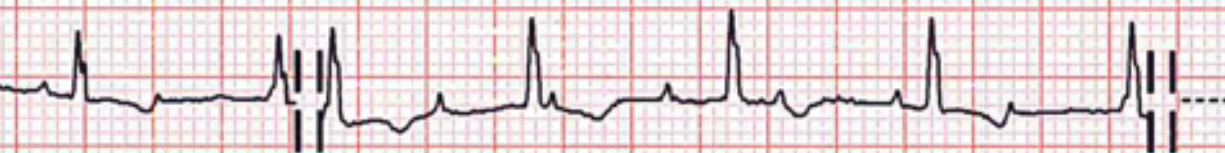

Arrhythmia heard on exam prior to dental cleaning

